VII-1 Osteom (Knochen)

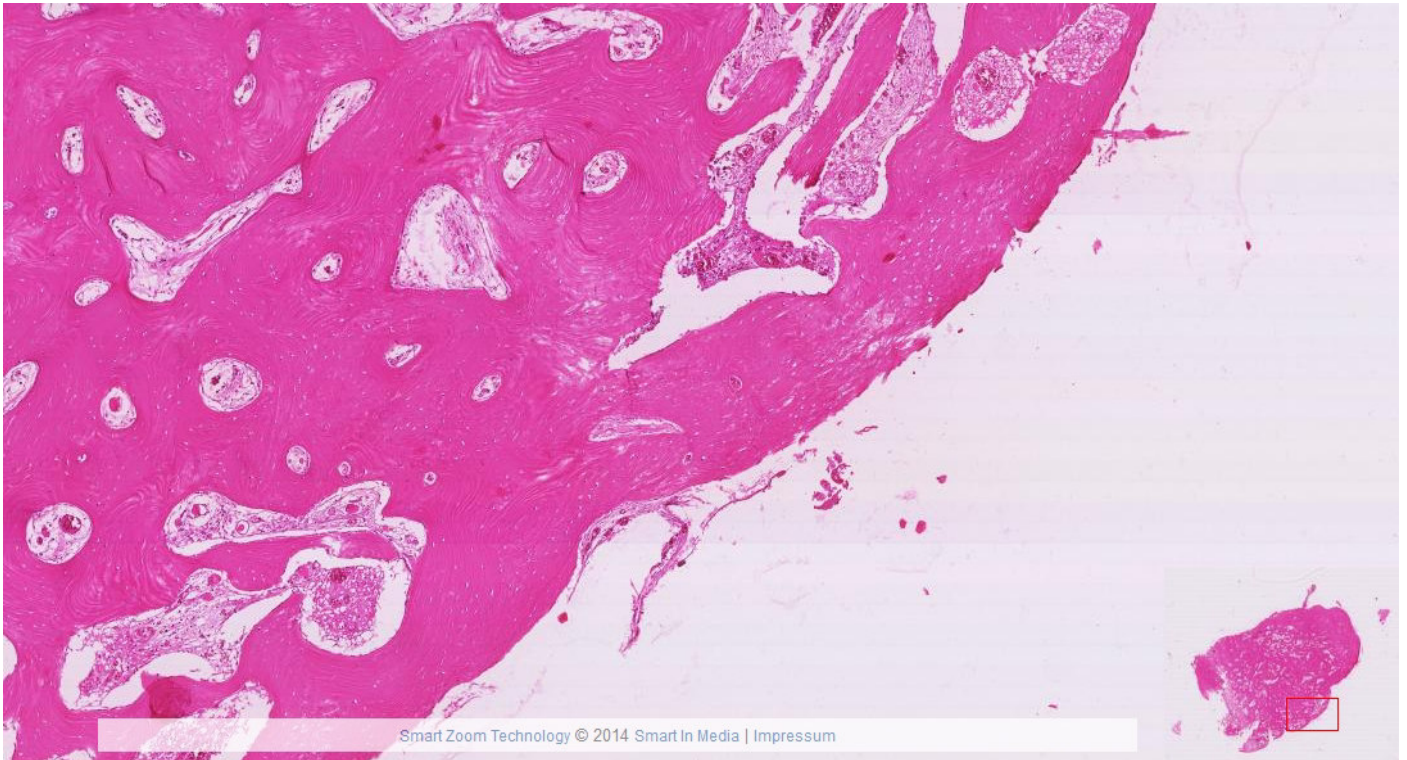

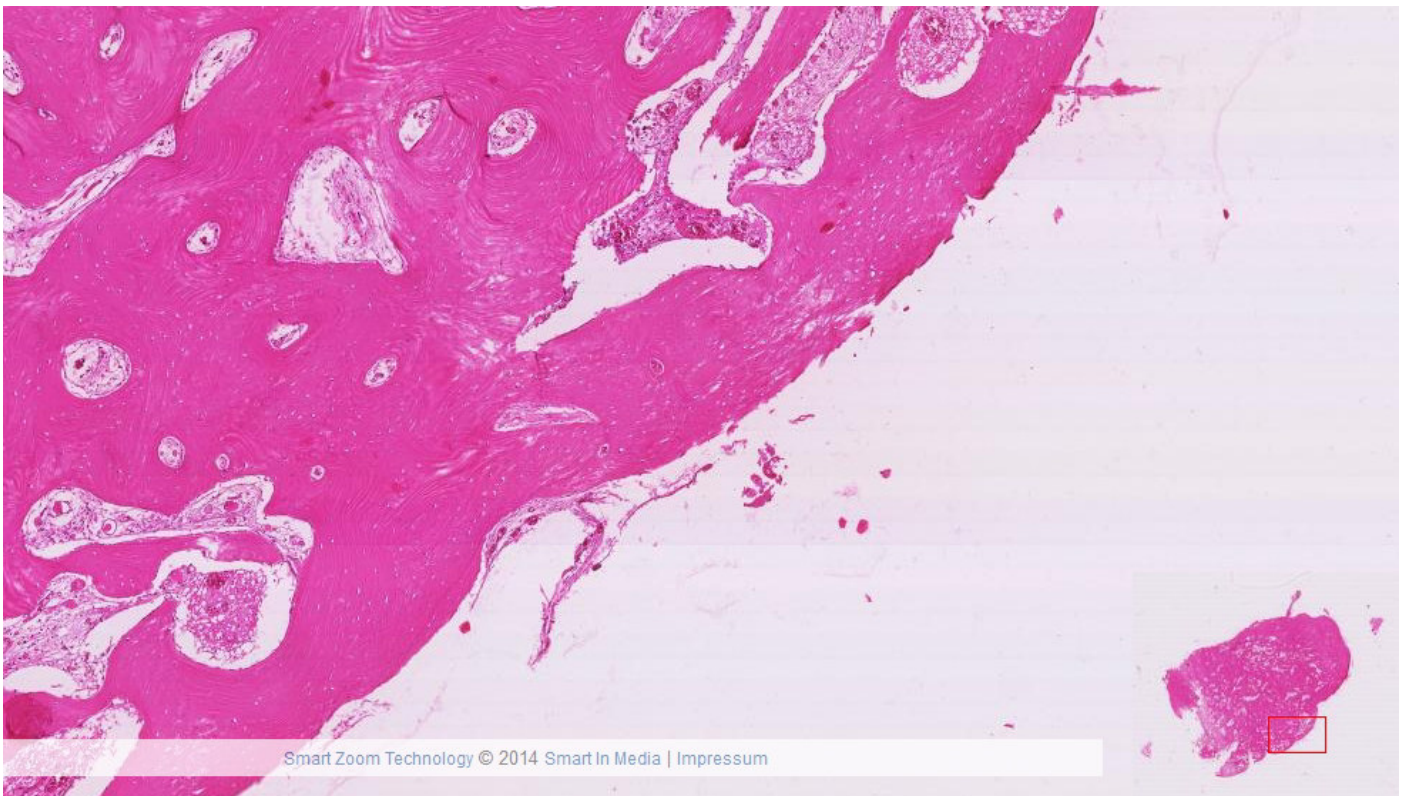

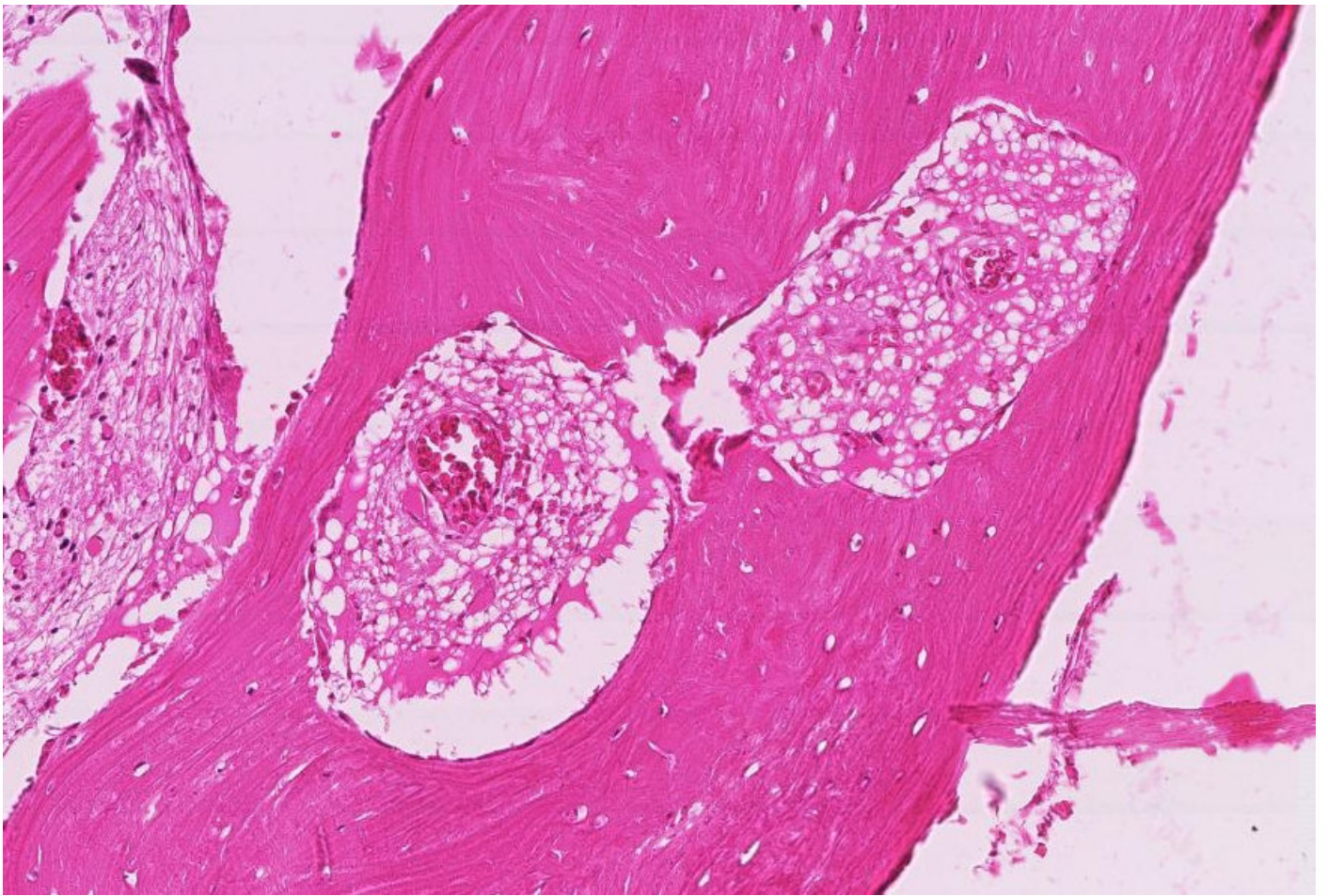

VII-2 Kapillares Hämangiom (Haut)



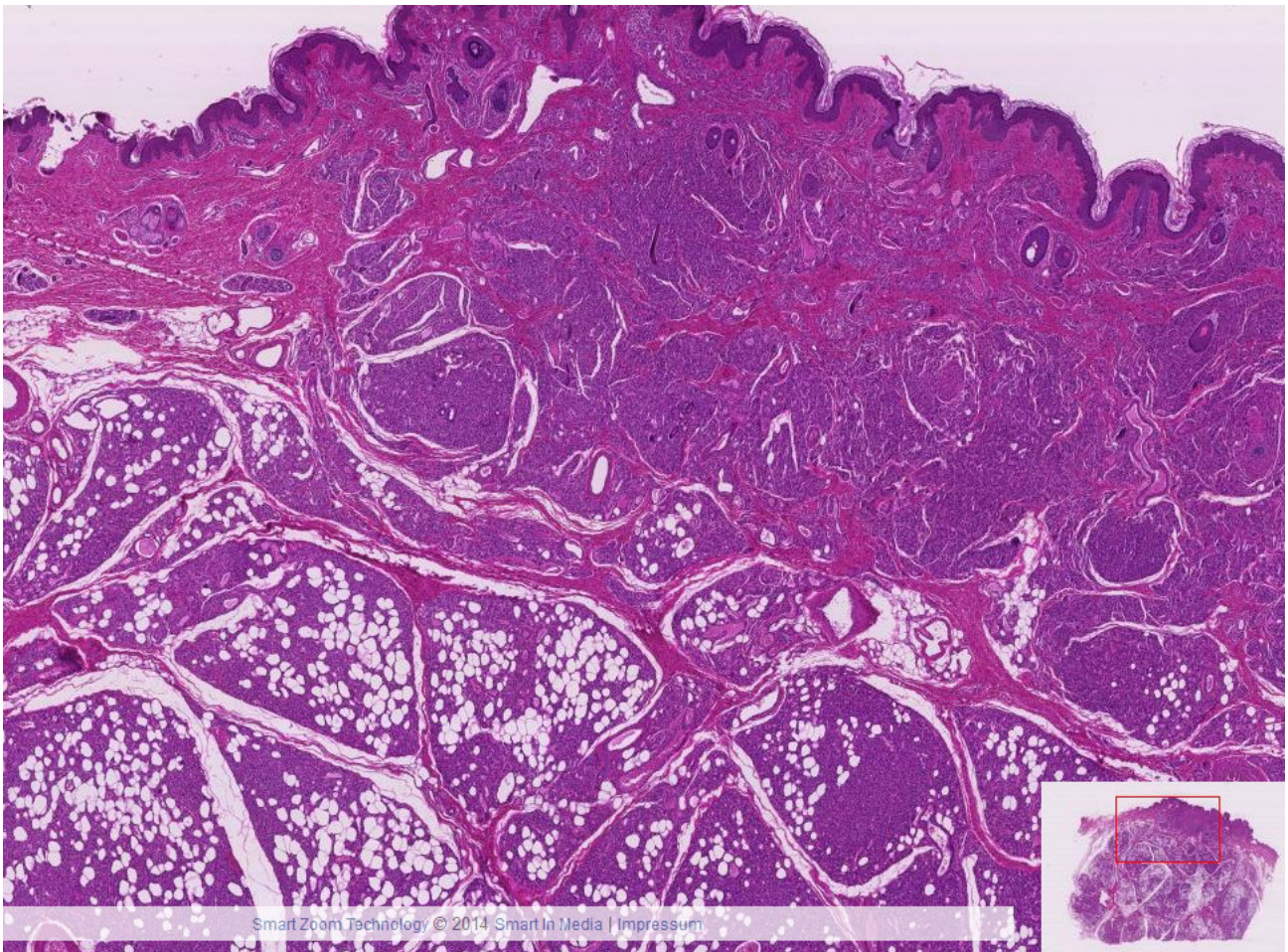

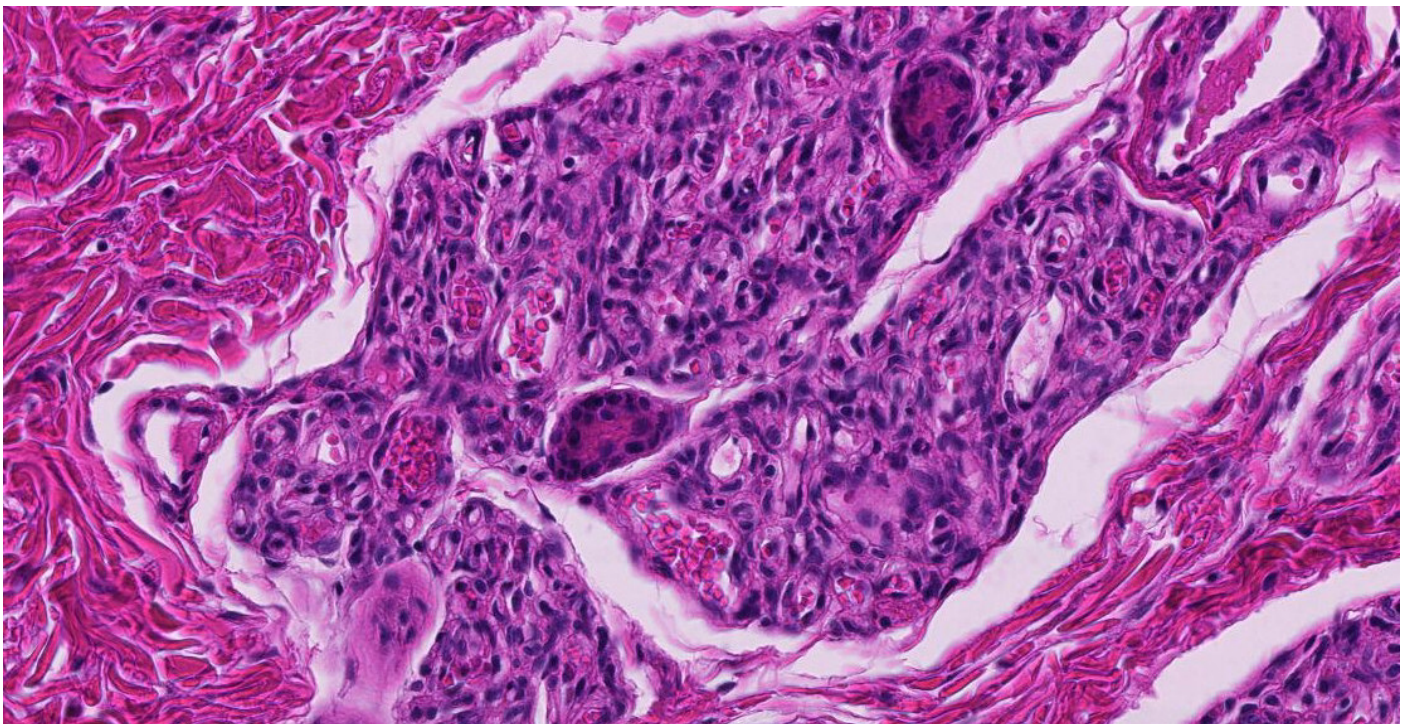

VII-3 Kavernoöses Hämangiom (Leber)

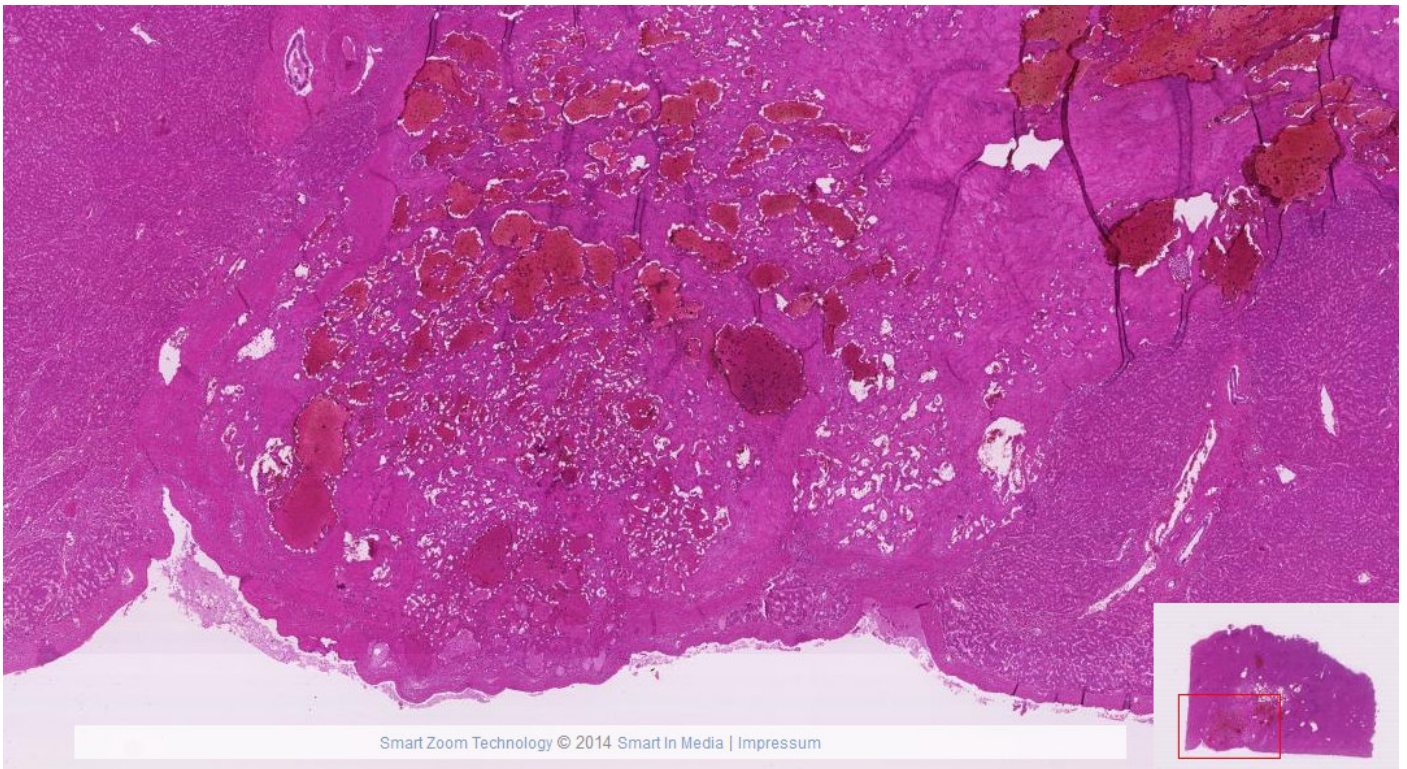

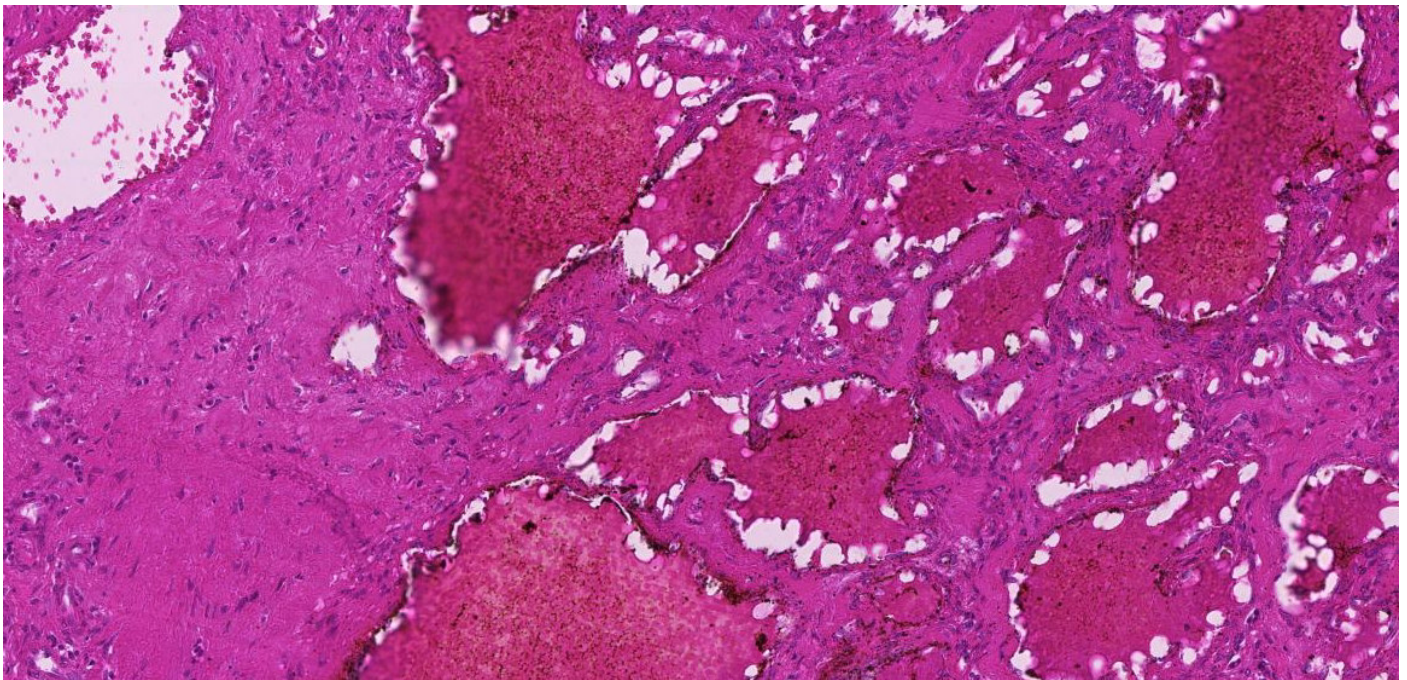

VII-4 Neuriom



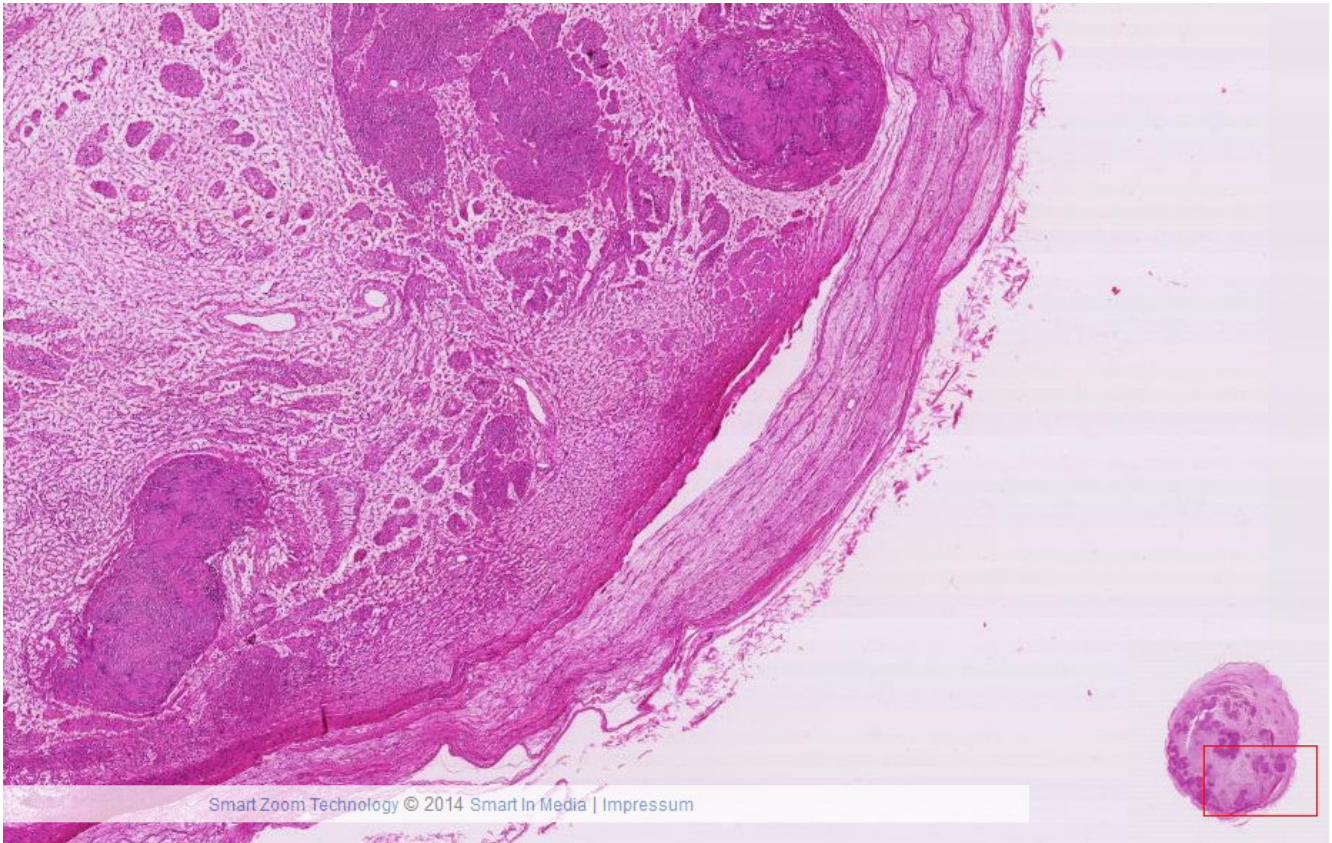

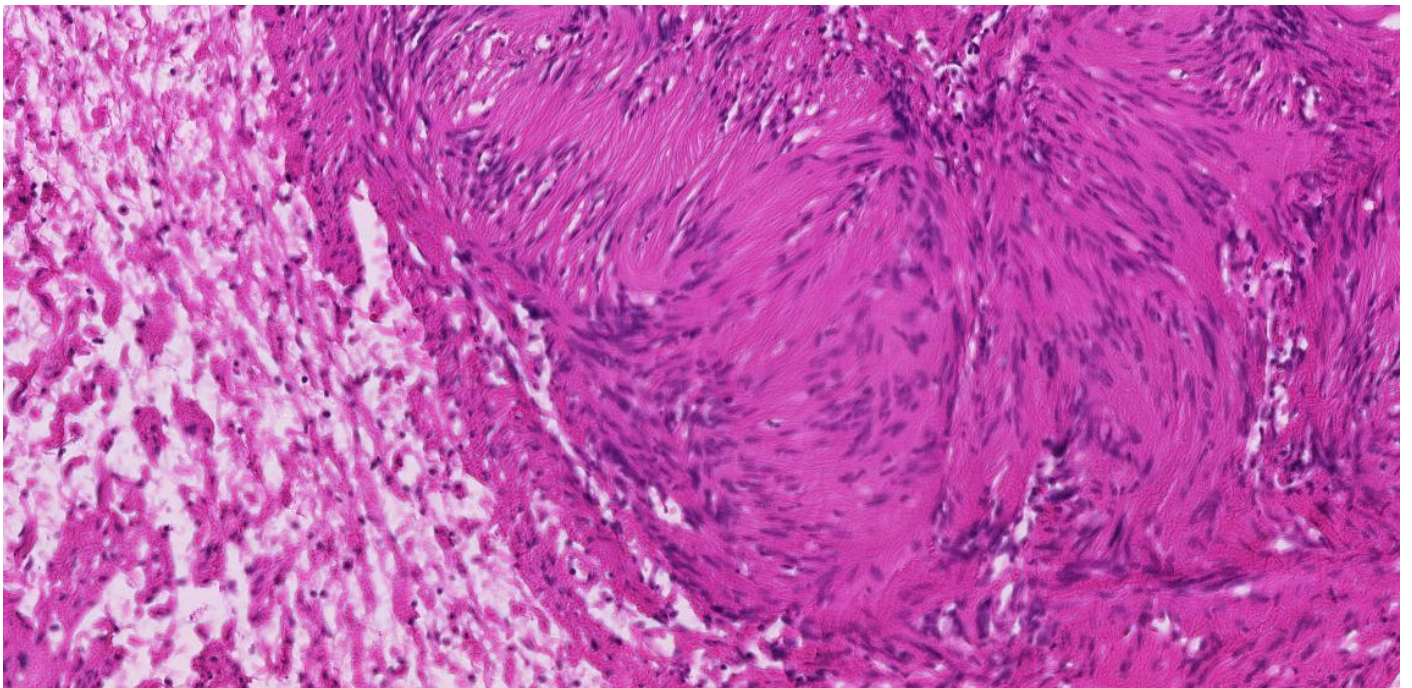

VII-5 Granularzelltumor (Zunge)





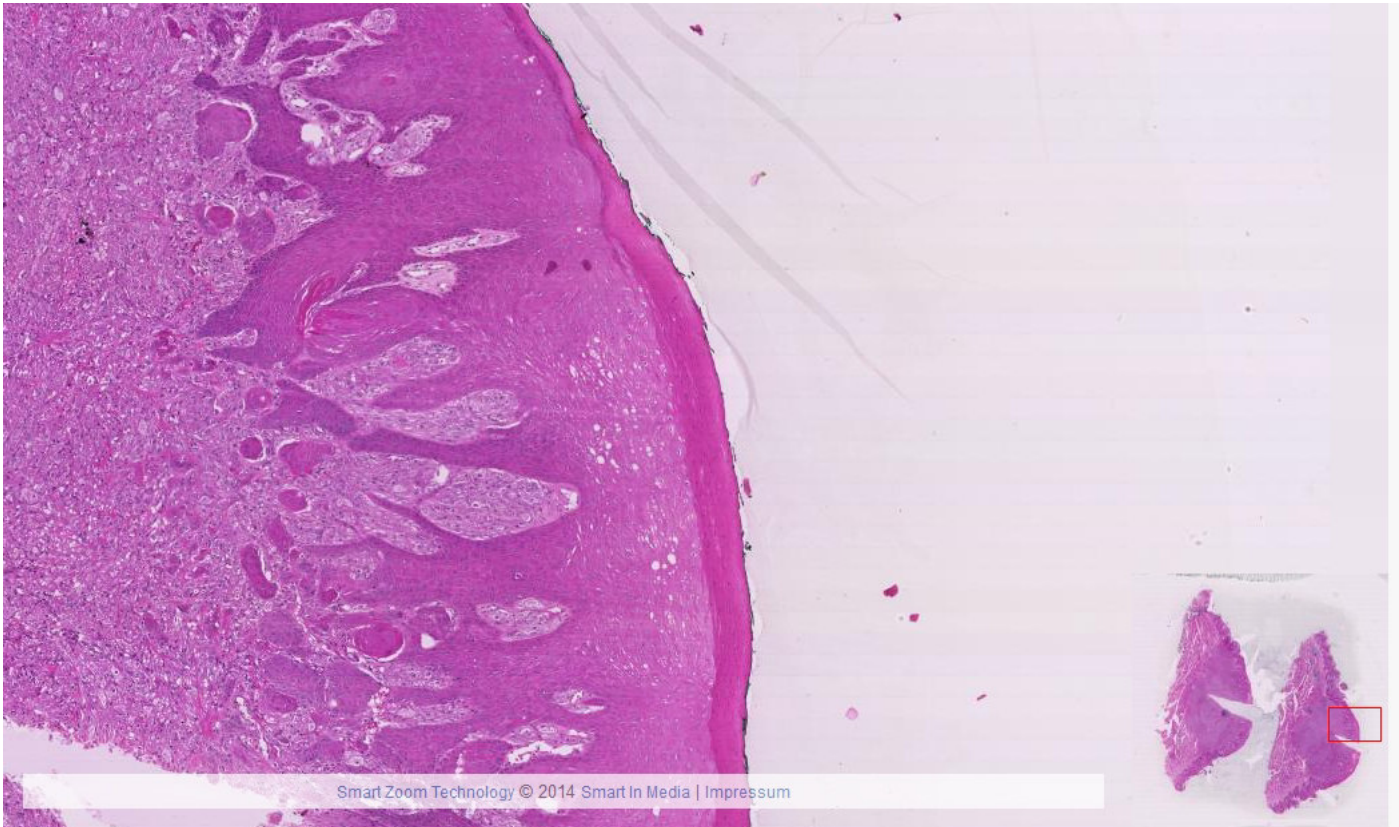

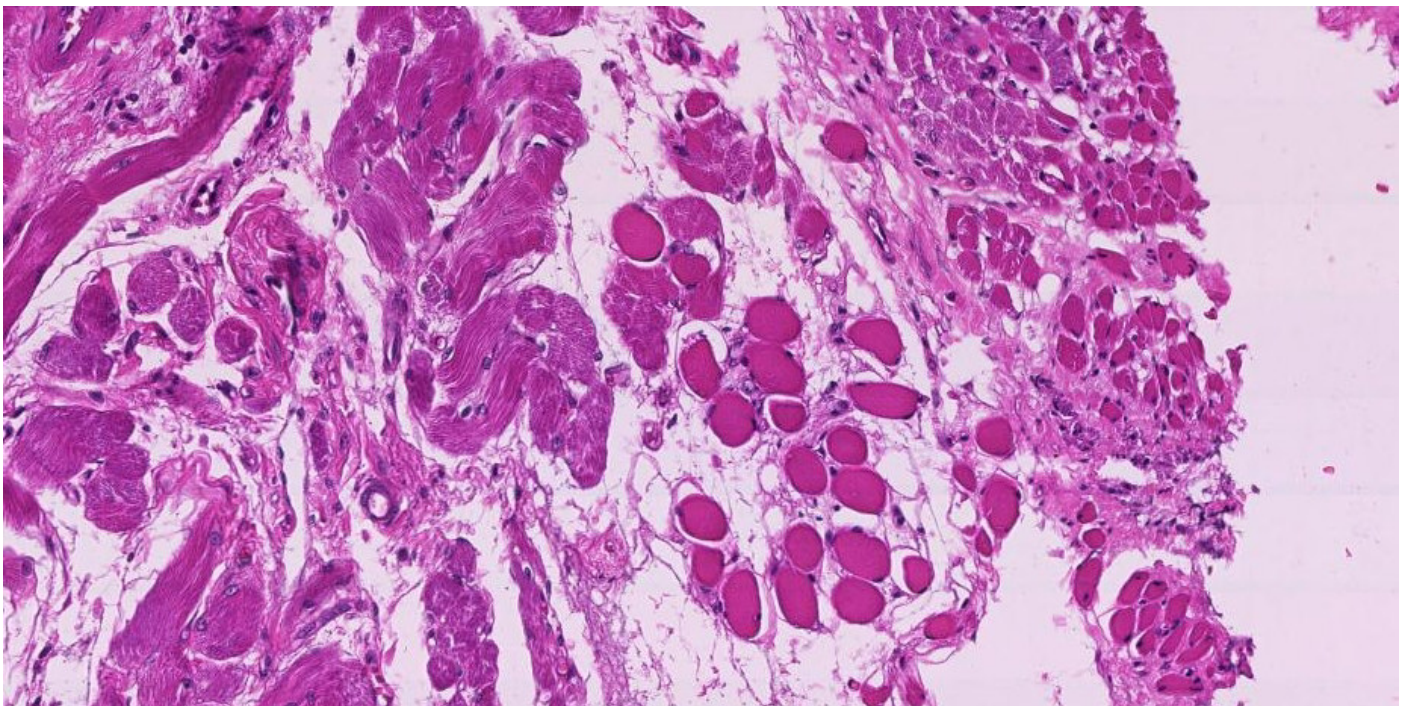

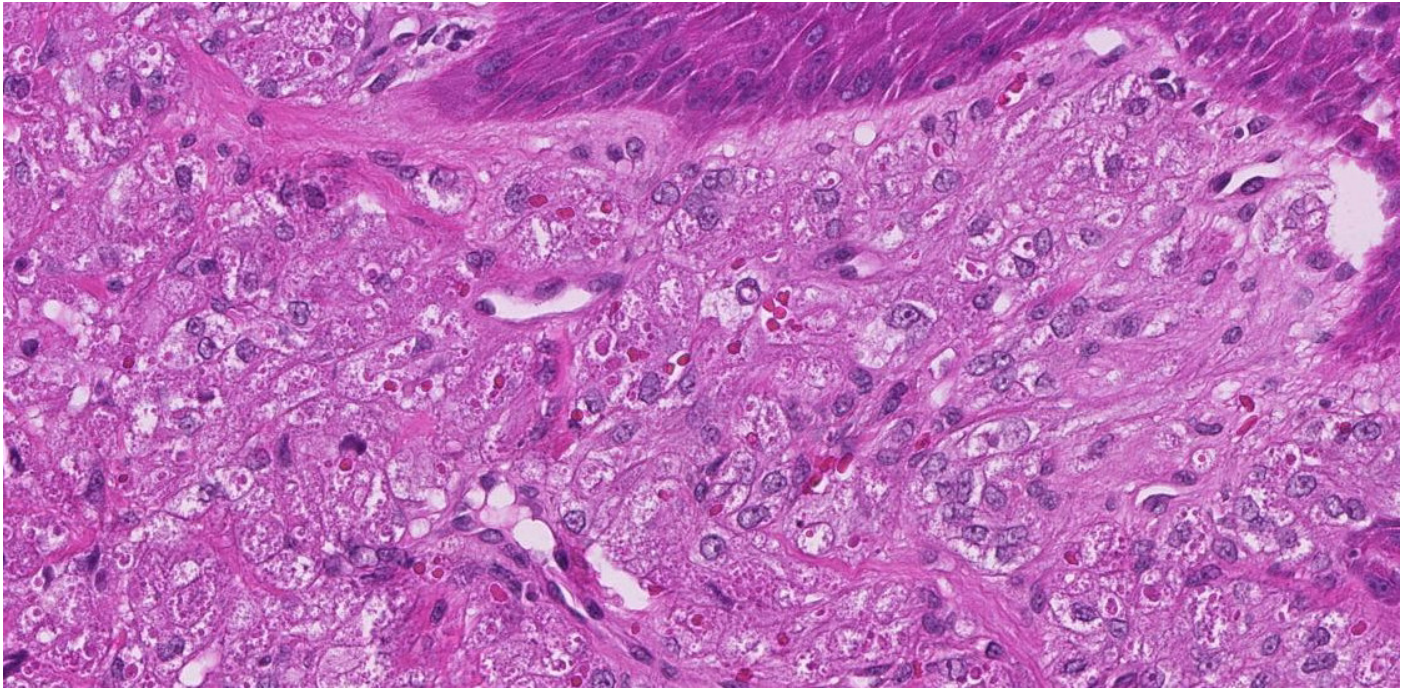

VII-6 Chondrosarkom (Knorpel)

