## II-1 Chronische Stauungsleber

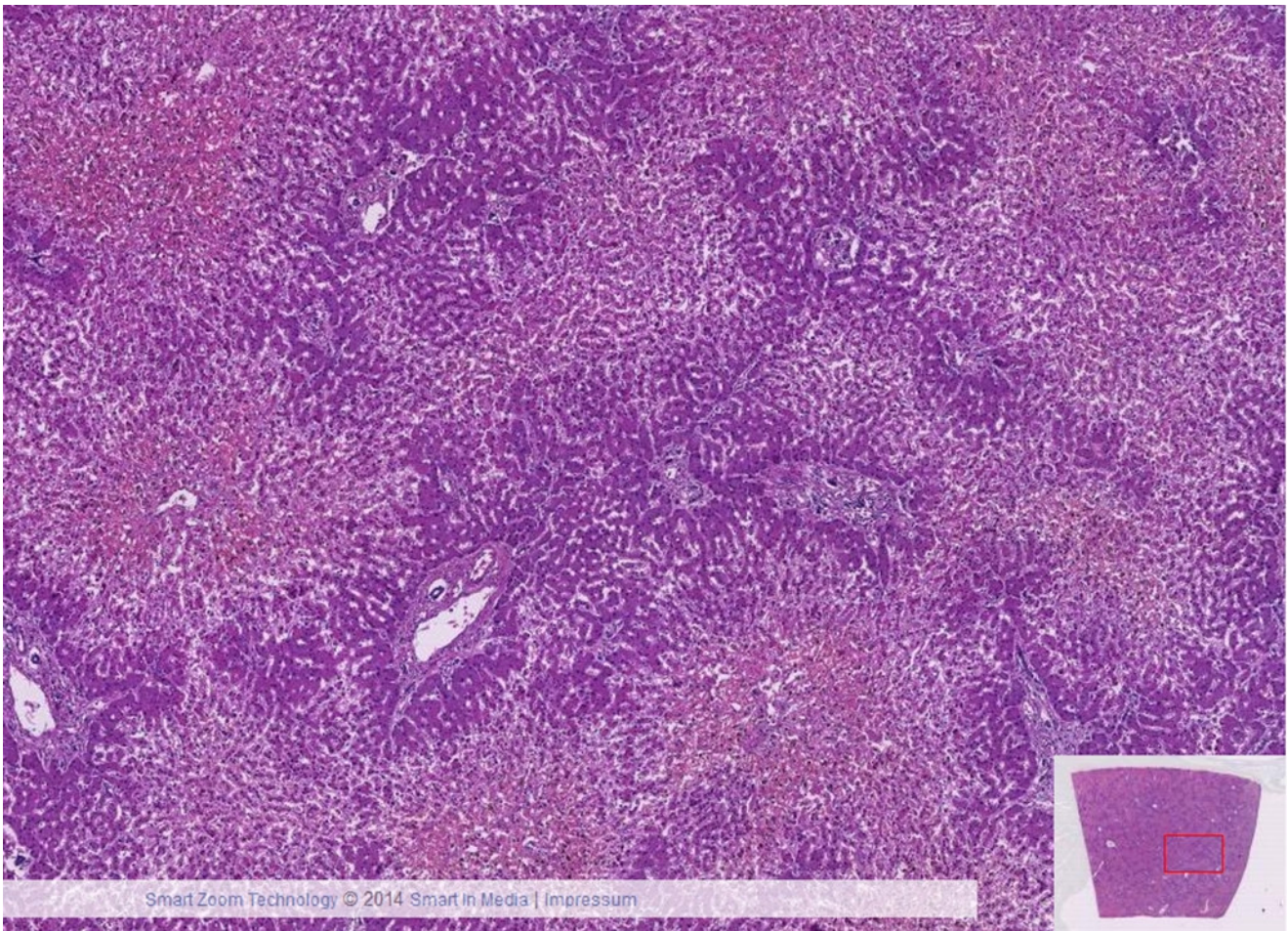

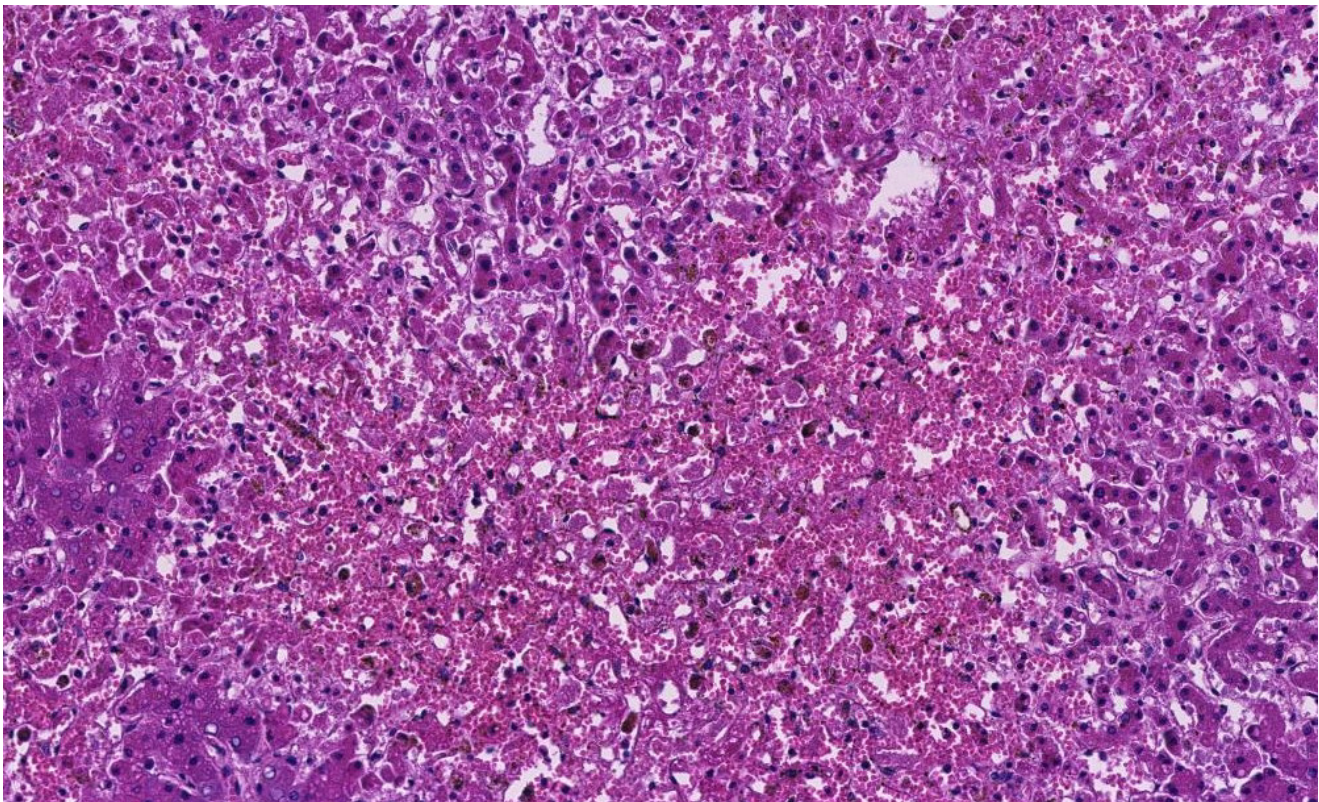

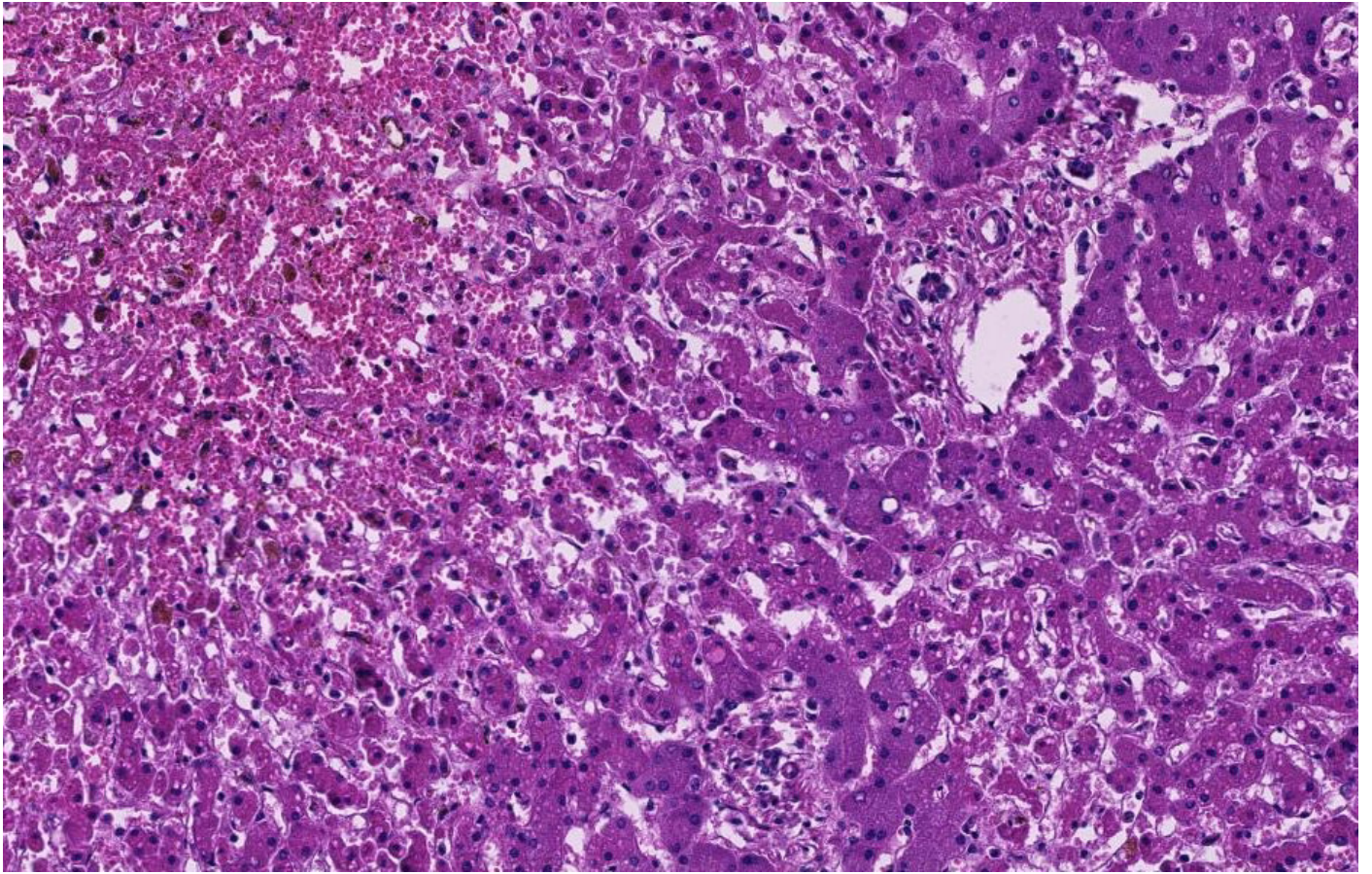

## II-2 Chronische Stauungslunge

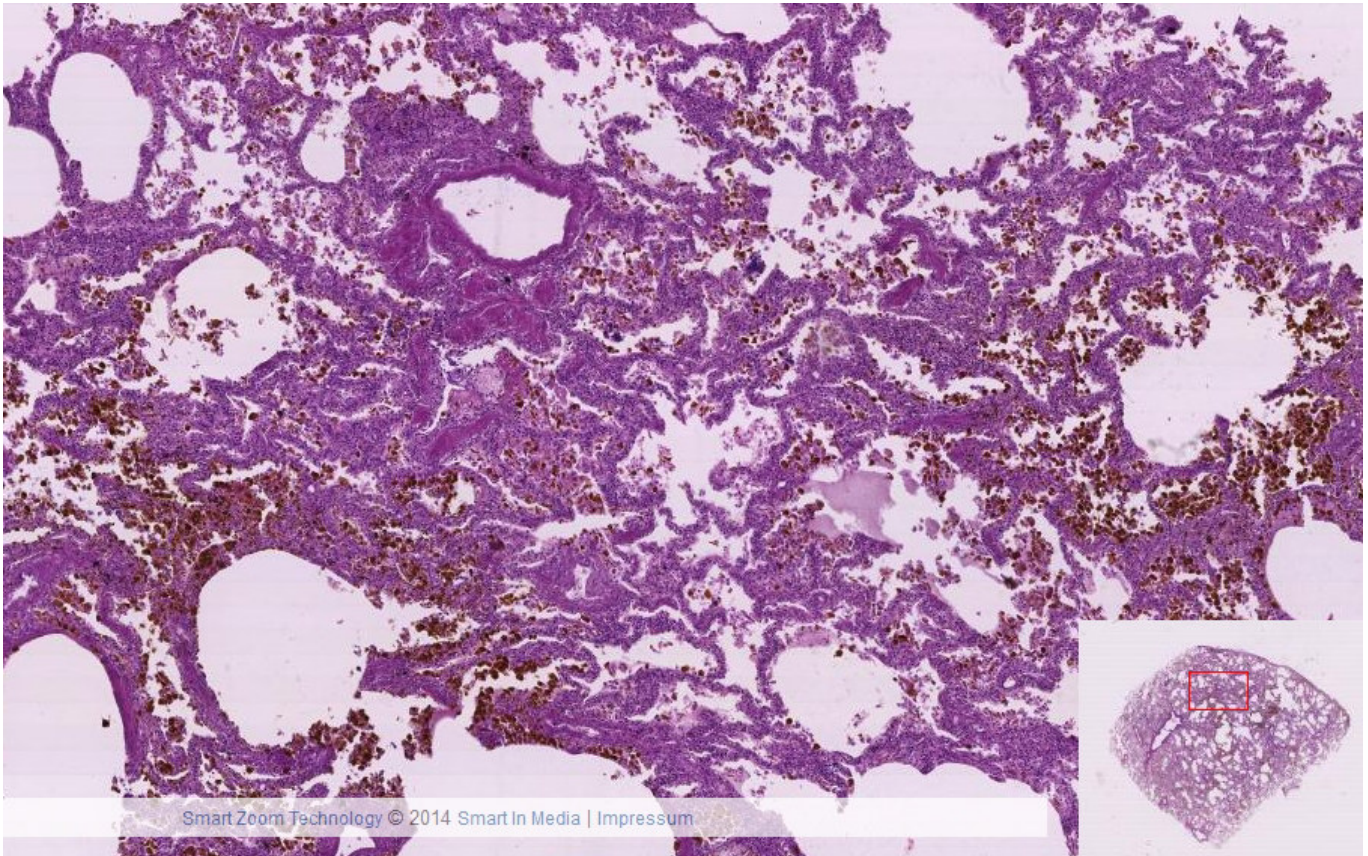

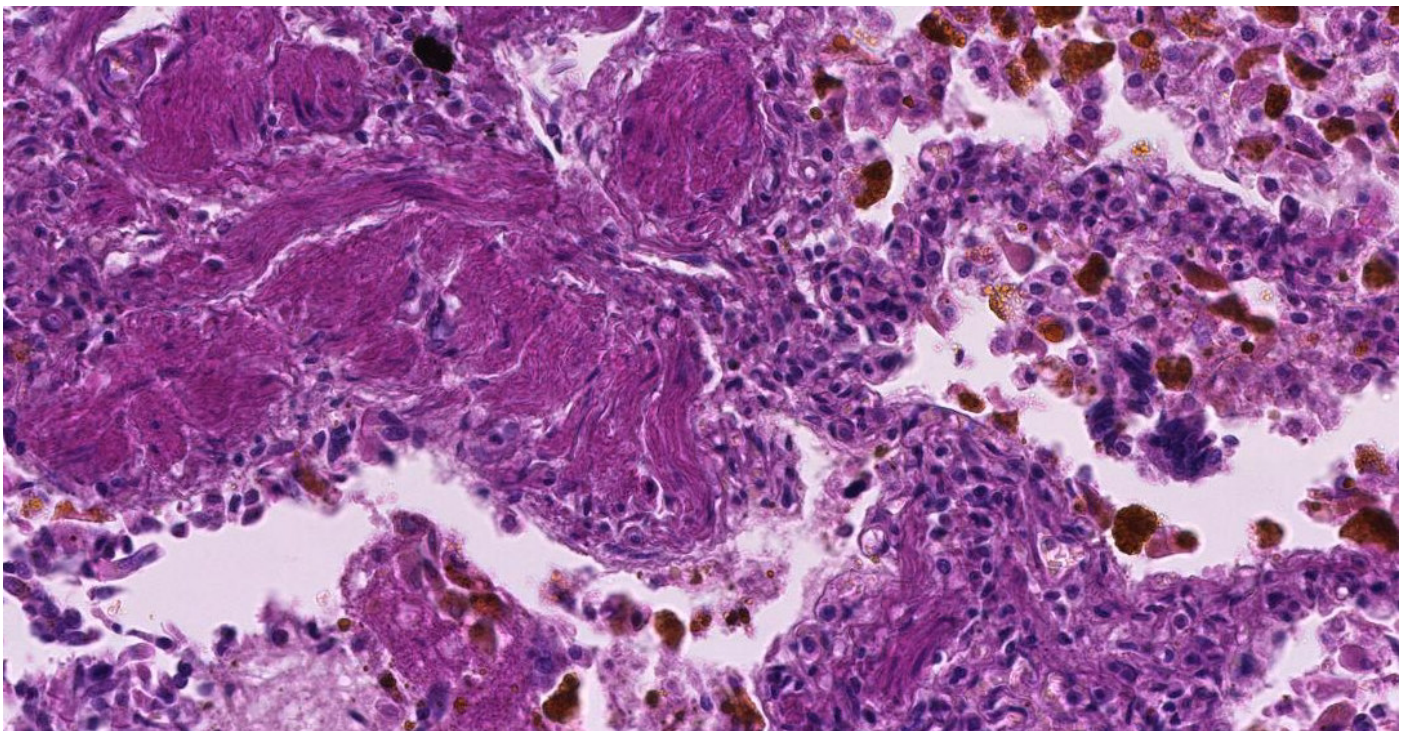

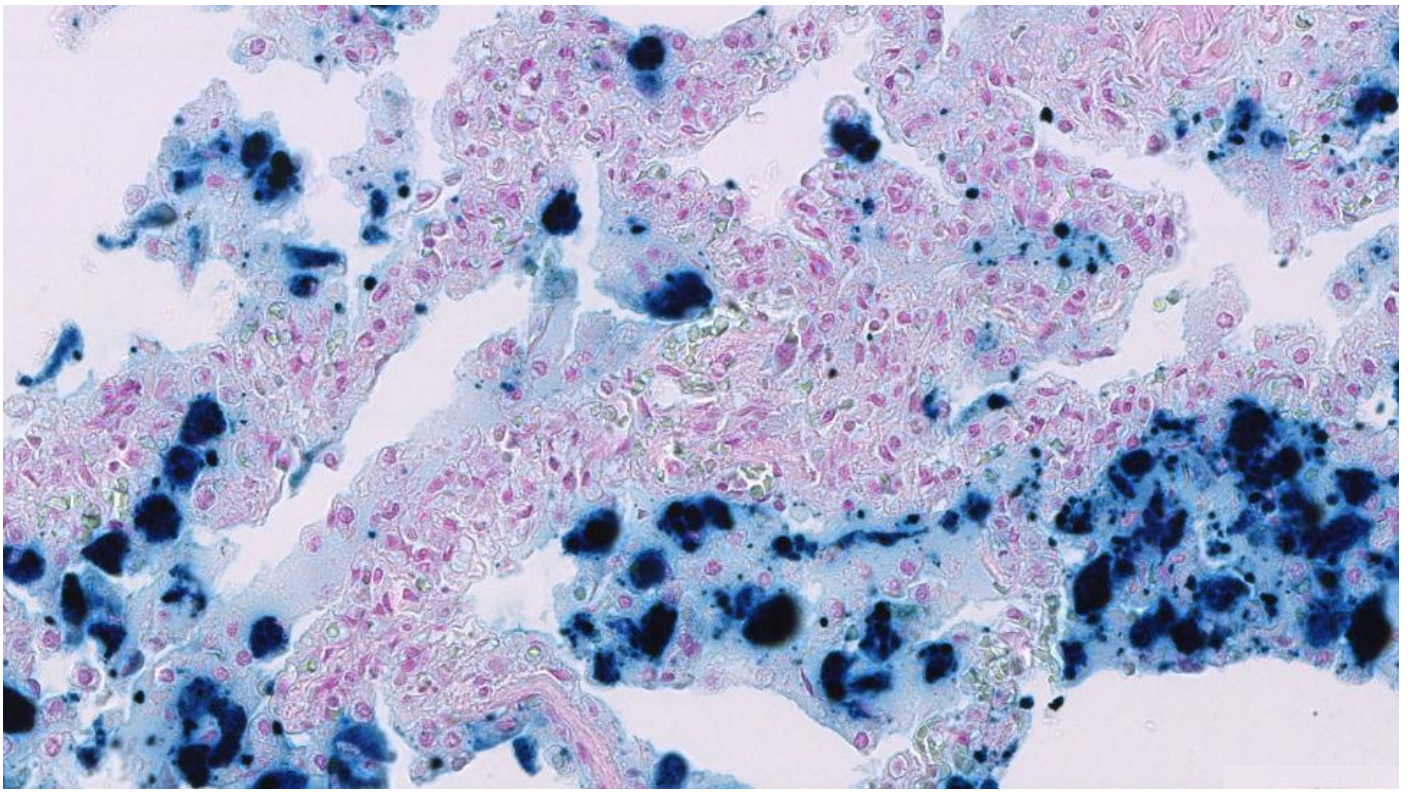

## II-4 Lungenödem



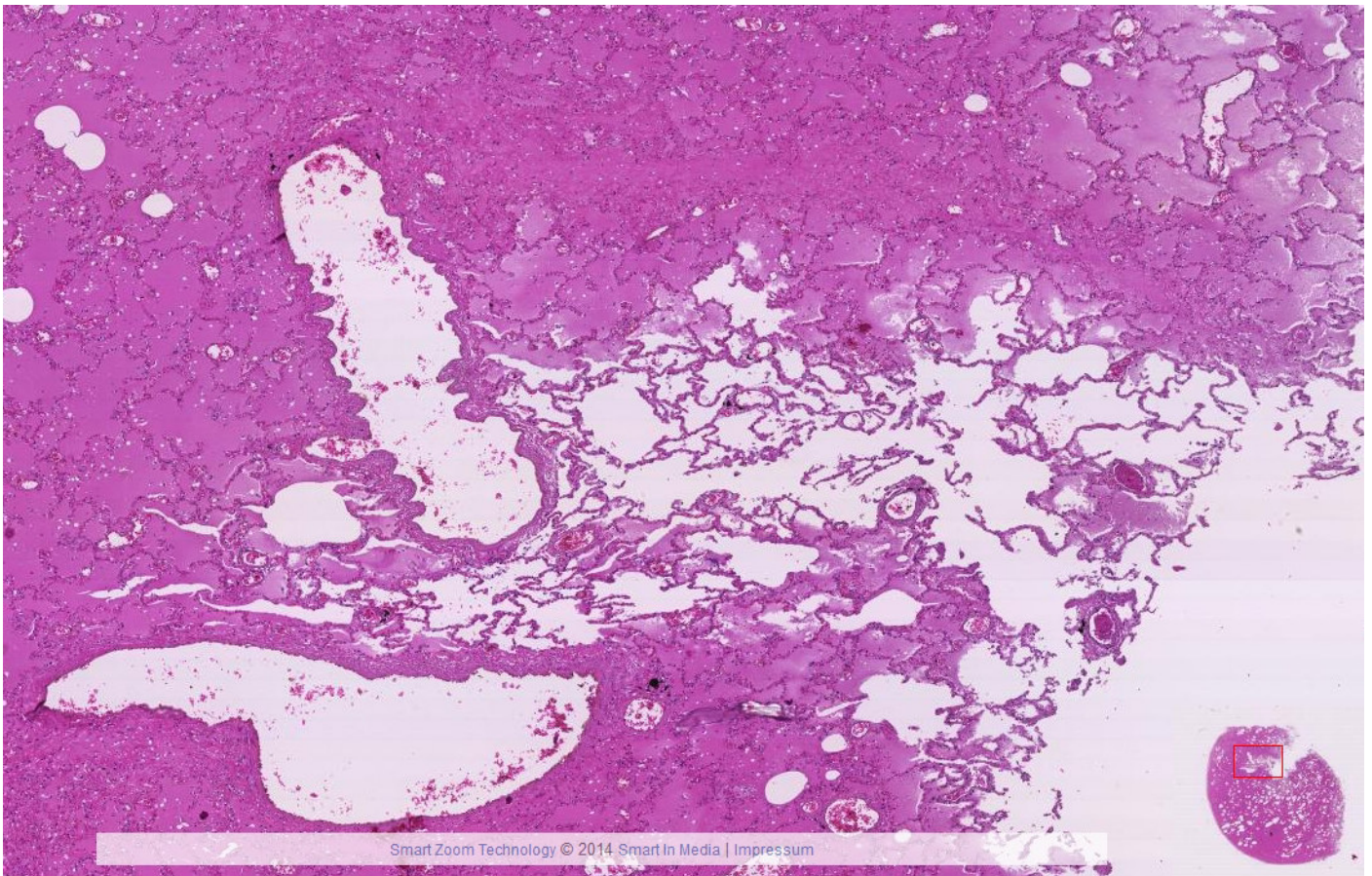

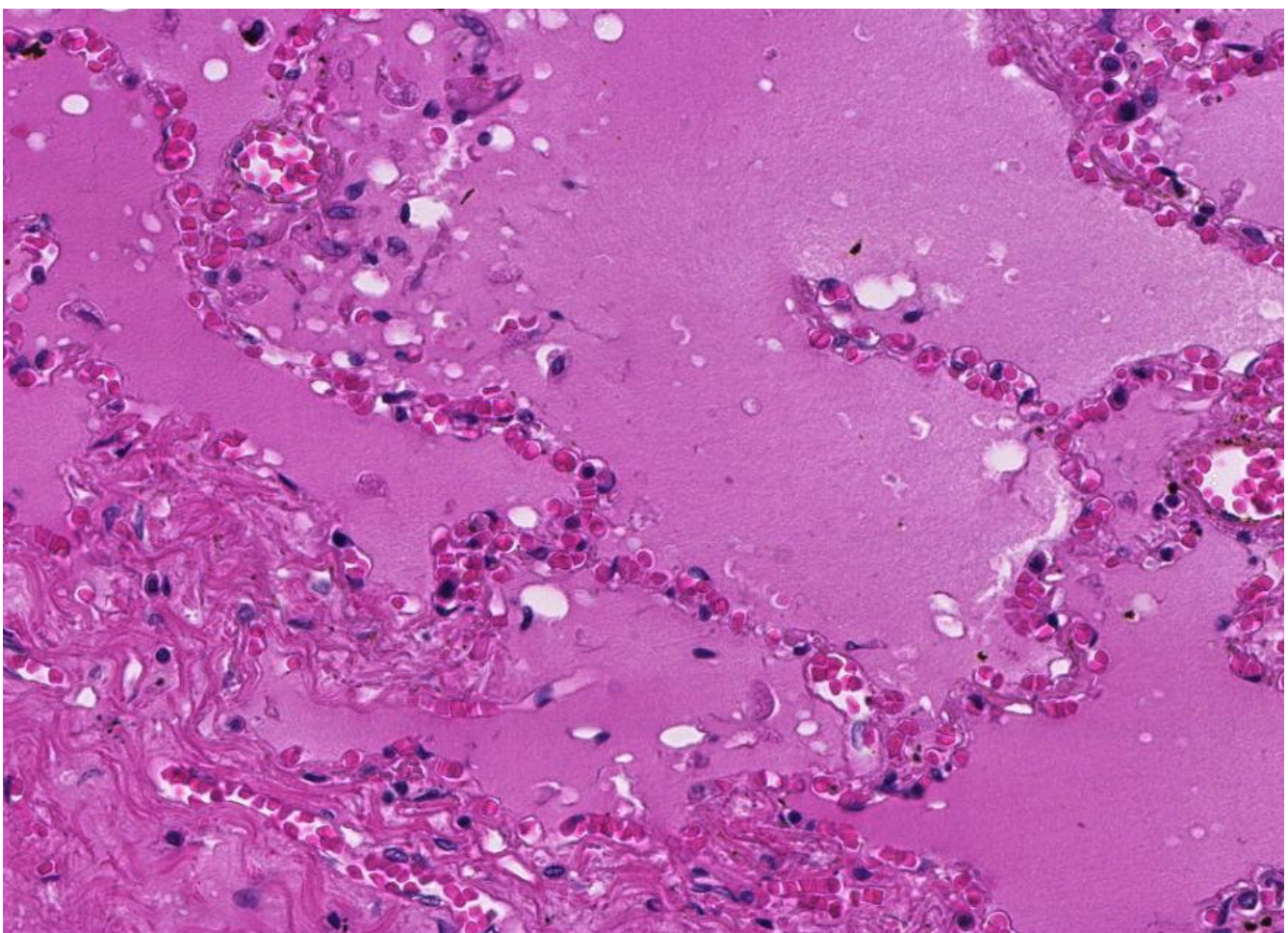

## II-5 Abscheidungsthrombus



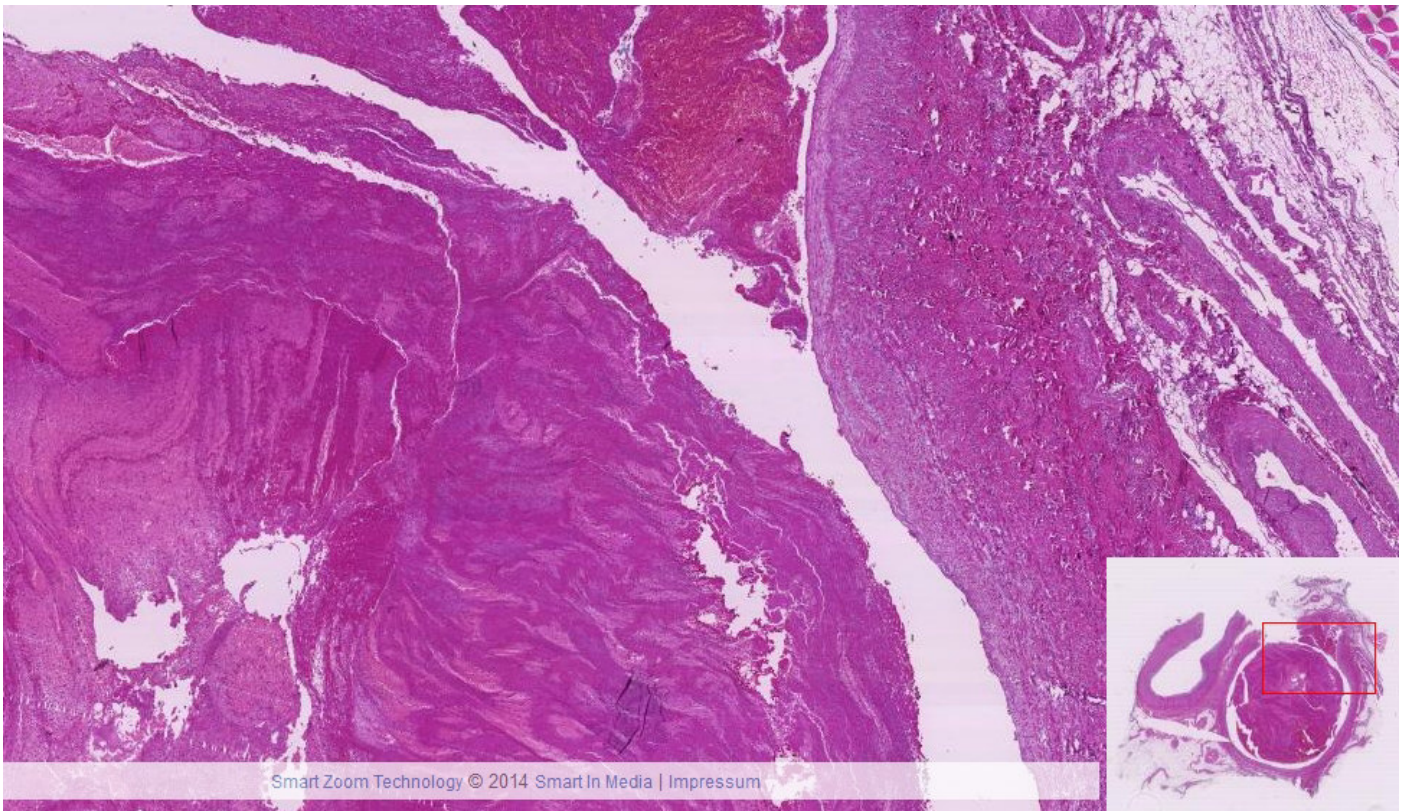

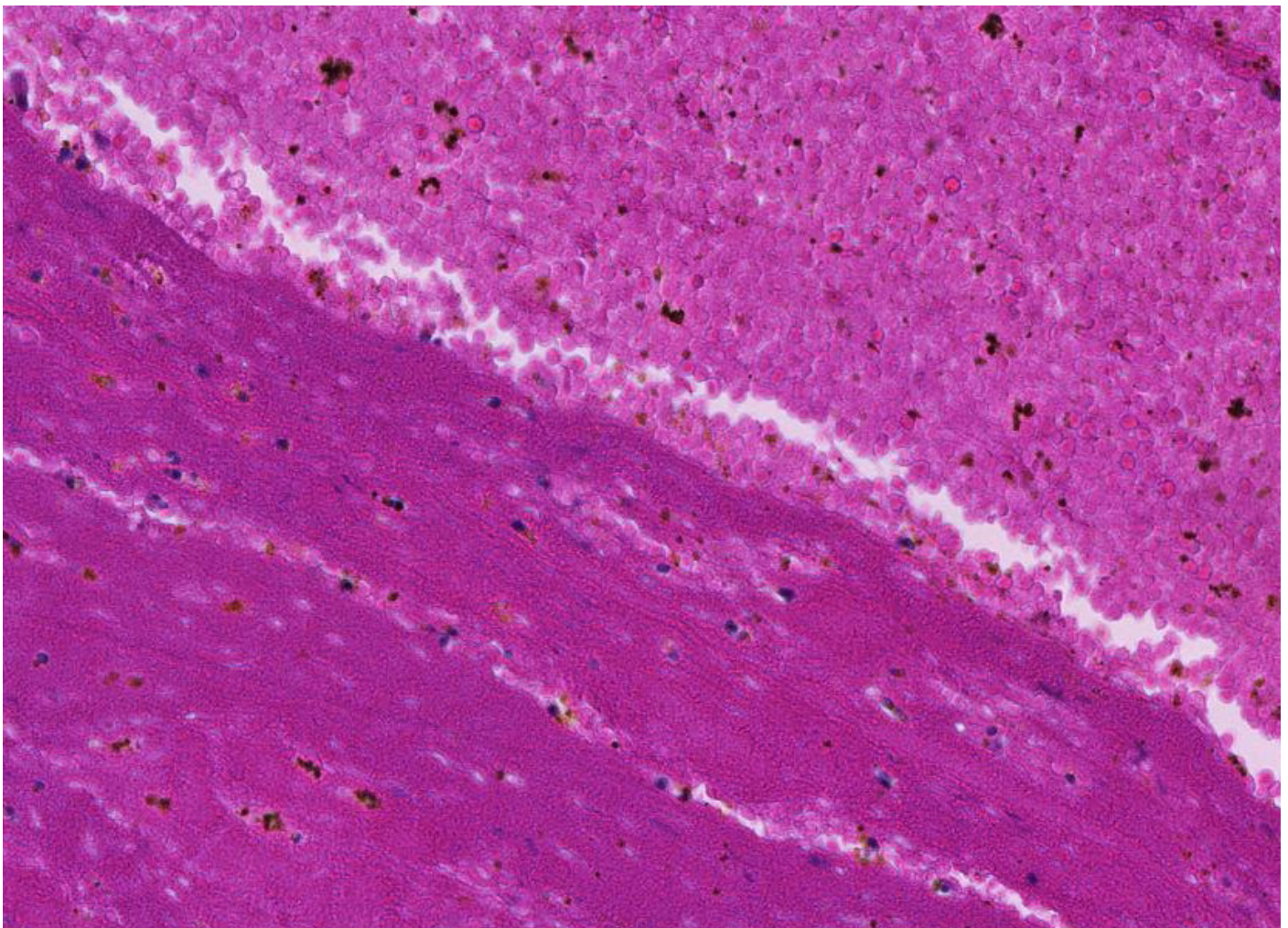

## II-6 Organisierte Thrombus





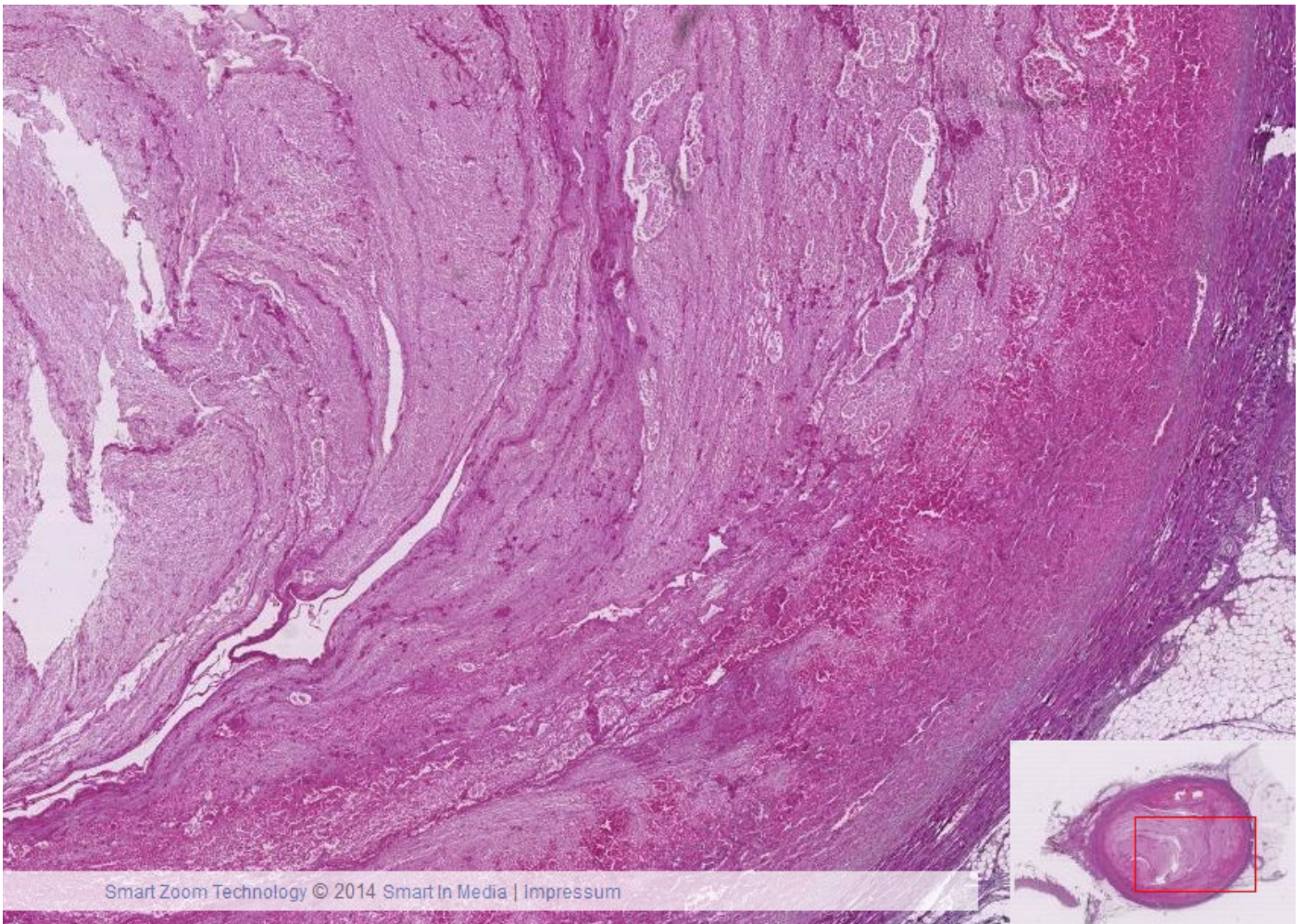

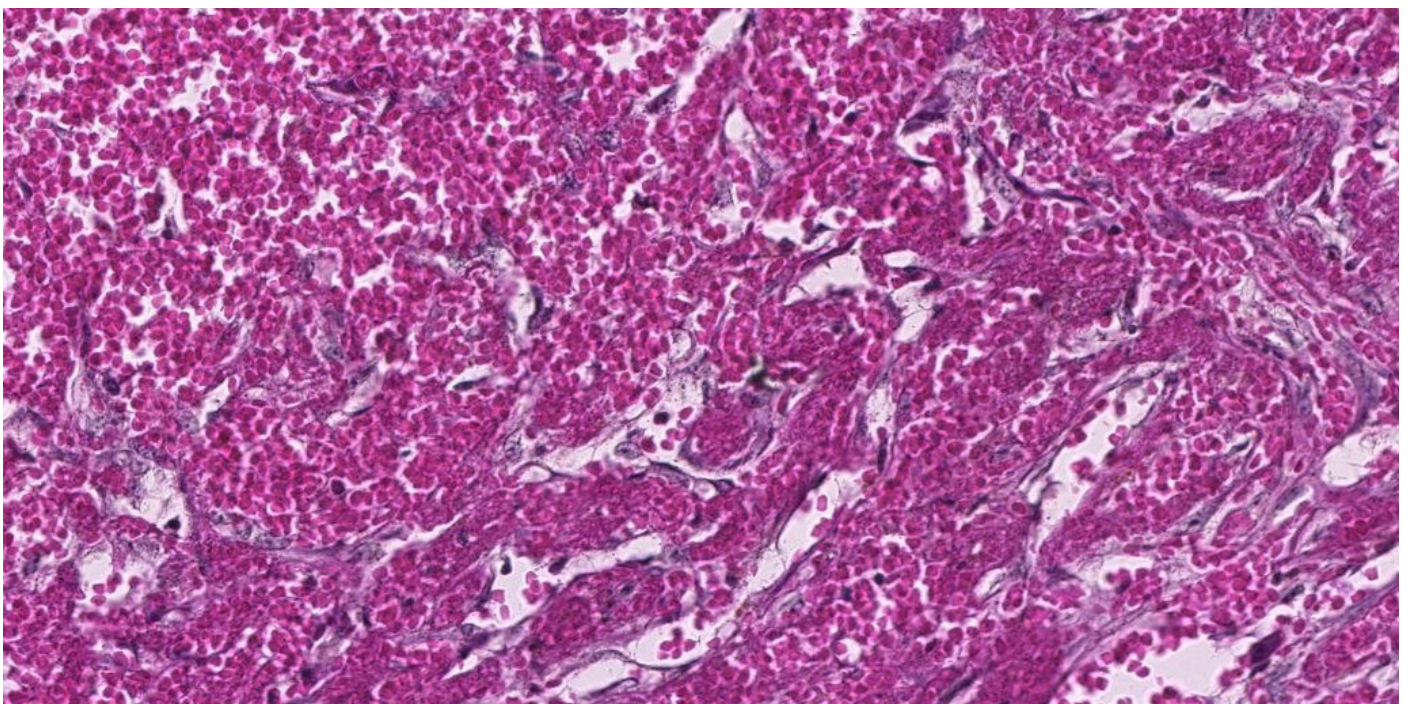

## II-7+8 Arteriosklerose





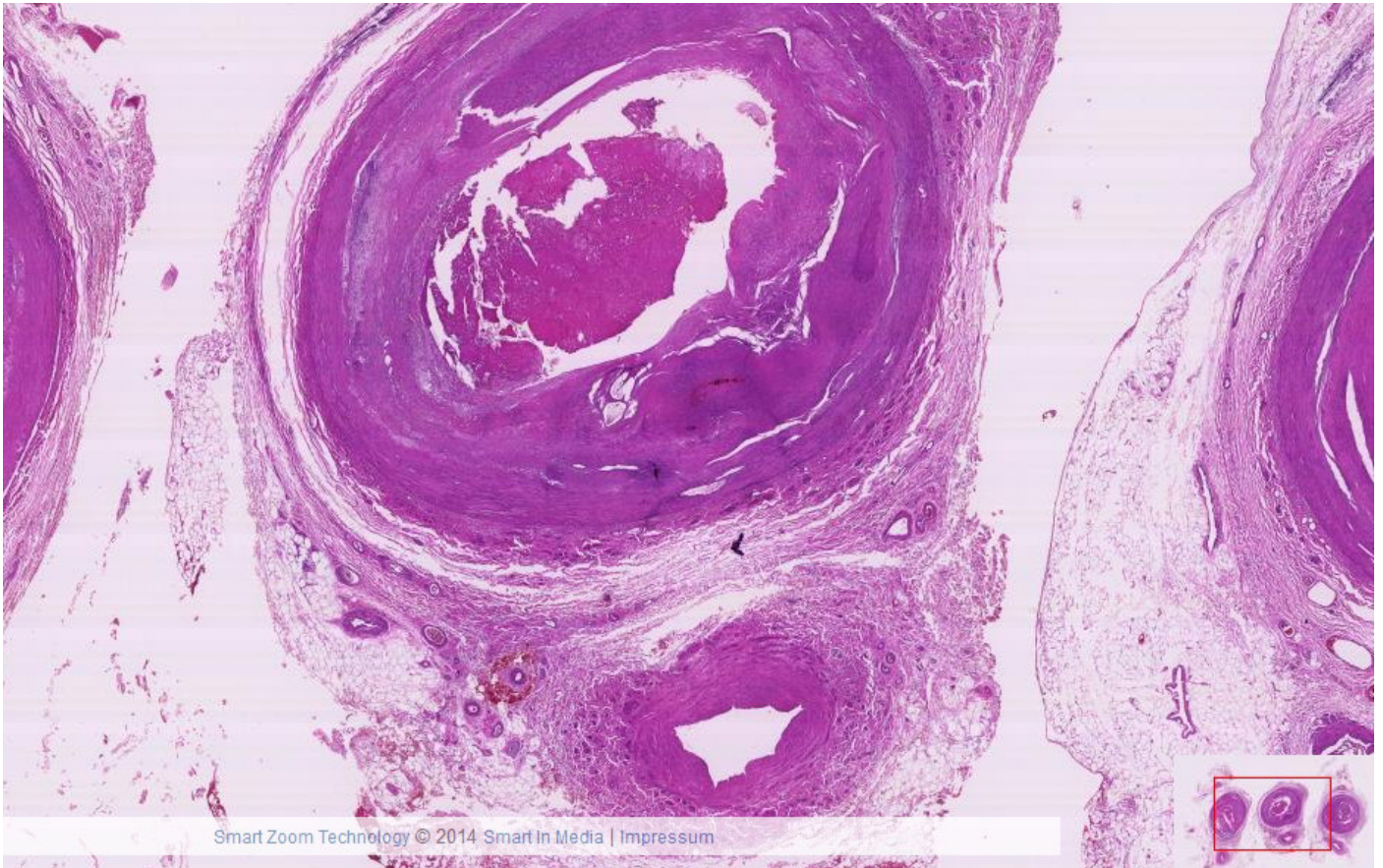

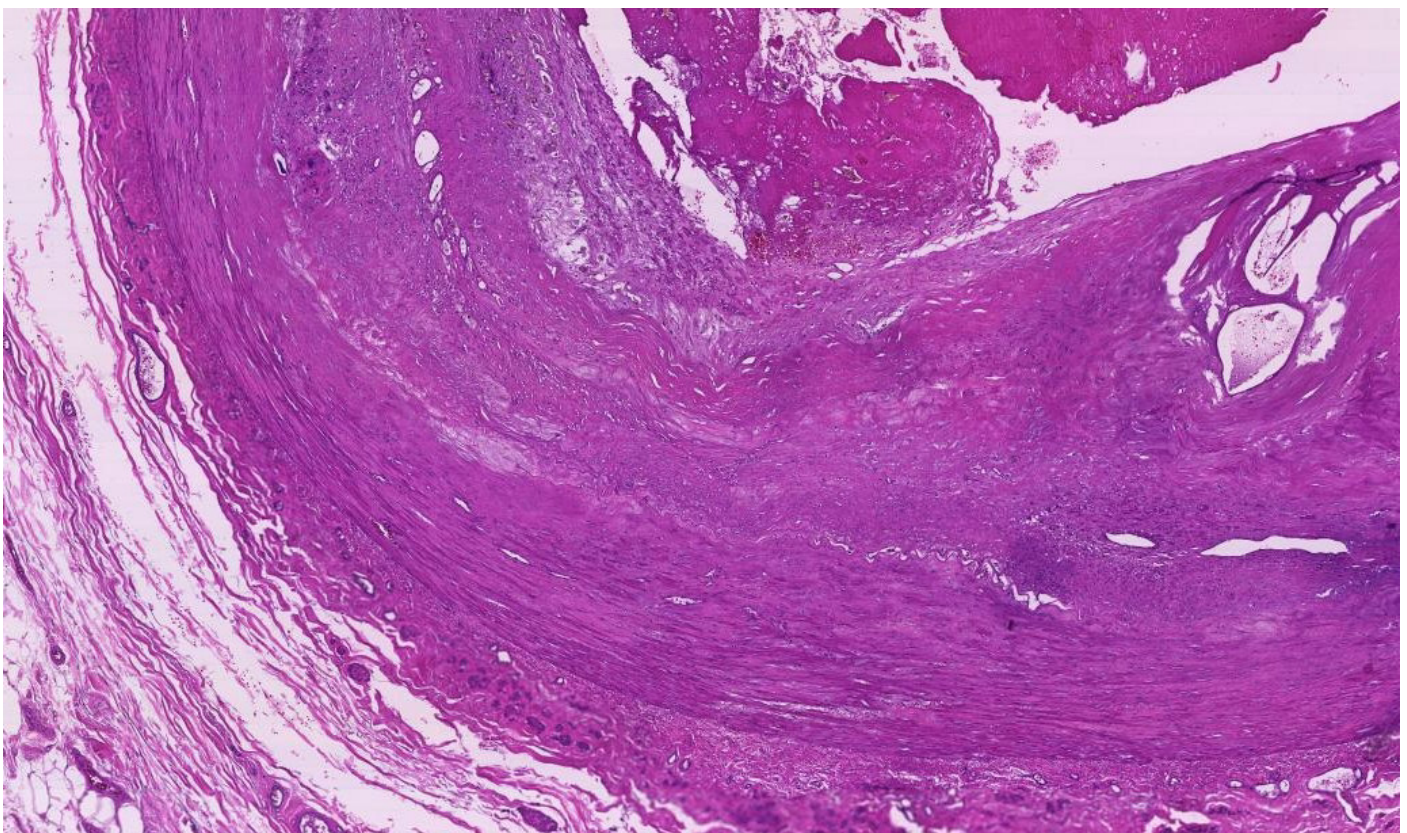

# Elastika van Gieson

